

Instructions For Use ABG-IFU

Rev. Date: August 1, 2019

Revision: 3

Page 1 of 3

P.O. Box 3286 - Logan, Utah 84323, U.S.A. - Tel. (800) 729-8350 - Fax (435) 755-0015 - www.scytek.com

SensiTek Horseradish Peroxidase

Uses/Limitations: A Ready-to-use streptavidin-horseradish peroxidase enzyme label designed for 3-step

immunohistochemistry protocols. Formulated to provide optimal staining with an incubation for 15-20 minutes. May be used with automated systems, reagent jars, and

manual dropping/pipetting.

Uses/Limitations: Not to be taken internally.

For In-Vitro Diagnostic use only.

Histological applications.

Do not use if reagent becomes cloudy. Do not use past expiration date.
Use caution when handling reagent.

Non-Sterile.

Control Tissue: Any well-fixed tissue.

Availability/Contents:

| Item # | <u>Volume</u> |
|--------|---------------|
| ABG008 | 8 ml |
| ABG015 | 15 ml |
| ABG125 | 125 ml |
| ABG500 | 500 ml |
| ABG999 | 1000 ml |

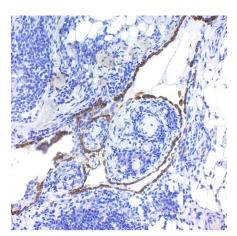

Human ovary stained with DAB and SensiTek Horseradish Peroxidase within an IHC protocol.

Storage: Store at 2-8°Centigrade. Product is stable for 18 months from date of manufacture.

Procedure:

Allow reagents to come to room temperature before use.

- 1. Deparaffinize and rehydrate tissue section.
- 2. If needed, incubate slide in hydrogen peroxide for 10-15 minutes to reduce nonspecific background staining due to endogenous peroxidase.
- 3. Wash 2 times in buffer.
- 4. If required, incubate tissue in digestive enzyme.
- 5. Wash 4 times in buffer.
- 6. Place slide in protein block (ScyTek's "Superblock") and incubate 5-10 minutes at room temperature to block nonspecific background staining. Note: Do not exceed 10 minutes or there may be a reduction in desired stain.









Instructions For Use ABG-IFU

Rev. Date: August 1, 2019

Revision: 3

Page 2 of 3

P.O. Box 3286 - Logan, Utah 84323, U.S.A. - Tel. (800) 729-8350 - Fax (435) 755-0015 - www.scytek.com

- 7. Wash 1 time in buffer.
- 8. Apply primary antibody and incubate according to manufacturer's protocol.
- 9. Wash 4 times in buffer.
- 10. Place slide in biotinylated link secondary antibody, and incubate per instructions.
- 11. Wash 4 times in buffer.
- 12. Place slide in Sensitek Horseradish Peroxidase, and incubate for 15-20 minutes.
- 13. Rinse 4 times in buffer.
- 14. Place slide in appropriate chromogenic substrate and incubate until desired reaction is achieved.
- 15. Counterstain and coverslip.

Troubleshooting Guide

Overstaining:

- 1. Concentration of the primary antibody was too high or the incubation time was too long.
- 2. Temperature during incubation was too high.
- 3. Incubation time with link antibody or streptavidin/enzyme label was too long.

Nonspecific Background Staining:

- 1. Rinsing between steps was inadequate.
- 2. Tissue was allowed to dry with reagents on.
- 3. Folds in tissue trapped reagents.
- 4. Tissue contains endogenous enzyme.
- 5. Tissue contains endogenous biotin.
- 6. Antigen migrated in tissue.
- 7. Excessive tissue adhesive on slides.
- 8. Inadequate blocking with protein block.

Weak Staining:

- 1. Primary antibody concentration was too low or incubation time was too short.
- 2. Reagents are past their expiration date.
- 3. Reagent is reaching the end of its useful life.
- 4. Counterstain or mounting media were incompatible and dissolved the chromogen reaction product.
- 5. Room temperature was excessively cool.
- 6. The primary antibody does not recognize an antigen that survives fixation and embedding in high enough amounts.
- 7. Excessive incubation with protein block (Super Block or normal serum).

No Staining:

- 1. Steps were inadvertently left out.
- 2. There is no relevant antigen in the tissue.
- 3. Chromogenic substrate does not match enzyme label.
- 4. One or more components have been inactivated.











Instructions For Use ABG-IFU

Rev. Date: August 1, 2019

Revision: 3

Page 3 of 3

P.O. Box 3286 - Logan, Utah 84323, U.S.A. - Tel. (800) 729-8350 - Fax (435) 755-0015 - www.scytek.com

References:

- Cayli, S., Eyibilen, A., Gurbuzler, L., Koc, S., Atay, G. A., Ekici, A., & Aladağ, I. (2012). Jab1 expression is associated with TGF-β1 signaling in chronic rhinosinusitis and nasal polyposis. *Acta Histochemica*, 114(1), 12–17. https://doi.org/10.1016/j.acthis.2011.01.005
- Eyibilen, A., Cayli, S., Aladag, I., Koç, S., Gurbuzler, L., & Atay, G. A. (2011). Distribution of matrix metalloproteinases MMP-1, MMP-2, MMP-8 and tissue inhibitor of matrix metalloproteinases- 2 in nasal polyposis and chronic rhinosinusitis. *Histology and Histopathology, Vol.26, No.5, 2011*. Retrieved from https://digitum.um.es/digitum/handle/10201/48634
- 3. Fujita, Y., Yoshida, T., Sakakura, Y., & Sakakura, T. (1999). Reconstruction of pleomorphic adenoma of the salivary glands in three-dimensional collagen gel matrix culture. *Virchows Archiv*, *434*(2), 137–143. https://doi.org/10.1007/s004280050317
- 4. Koç, M., Kumral, Z. N. Ö., Özkan, N., Memi, G., Kaçar, Ö., Bilsel, S., ... Yeğen, B. Ç. (2014). Obestatin improves ischemia/reperfusion-induced renal injury in rats via its antioxidant and anti-apoptotic effects: Role of the nitric oxide. *Peptides*, 60, 23–31. https://doi.org/10.1016/j.peptides.2014.07.019
- 5. Ortak, H., Cayli, S., Ocaklı, S., Söğüt, E., Ekici, F., Tas, U., & Demir, S. (2013). Age-related changes of aquaporin expression patterns in the postnatal rat retina. *Acta Histochemica*, 115(4), 382–388. https://doi.org/10.1016/j.acthis.2012.09.013
- Yasui, W., Tahara, E., Tahara, H., Fujimoto, J., Naka, K., Nakayama, J., ... Tahara, E. (1999). Immunohistochemical Detection of Human Telomerase Reverse Transcriptase in Normal Mucosa and Precancerous Lesions of the Stomach. *Japanese Journal of Cancer Research*, 90(6), 589–595. https://doi.org/10.1111/j.1349-7006.1999.tb00787.x
- Yoshida, T., Matsumoto, E.-I., Hanamura, N., Kalembeyi, I., Katsuta, K., Ishihara, A., & Sakakura, T. (1997). Co-expression of tenascin and fibronectin in epithelial and stromal cells of benign lesions and ductal carcinomas in the human breast. *The Journal of Pathology*, 182(4), 421–428. <a href="https://doi.org/10.1002/(SICI)1096-9896(199708)182:4<421::AID-PATH886>3.0.CO;2-U





